**FIG. 1**



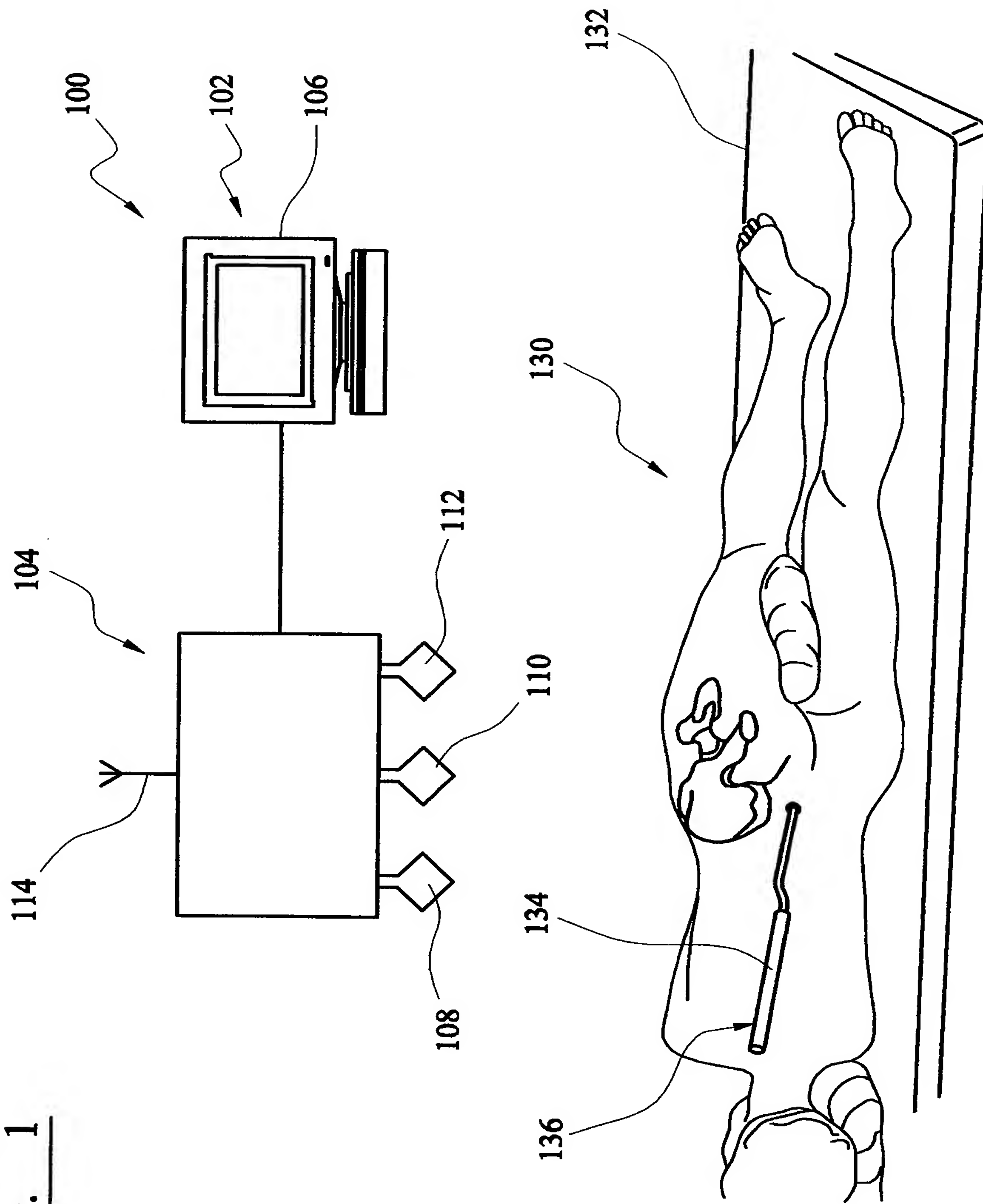

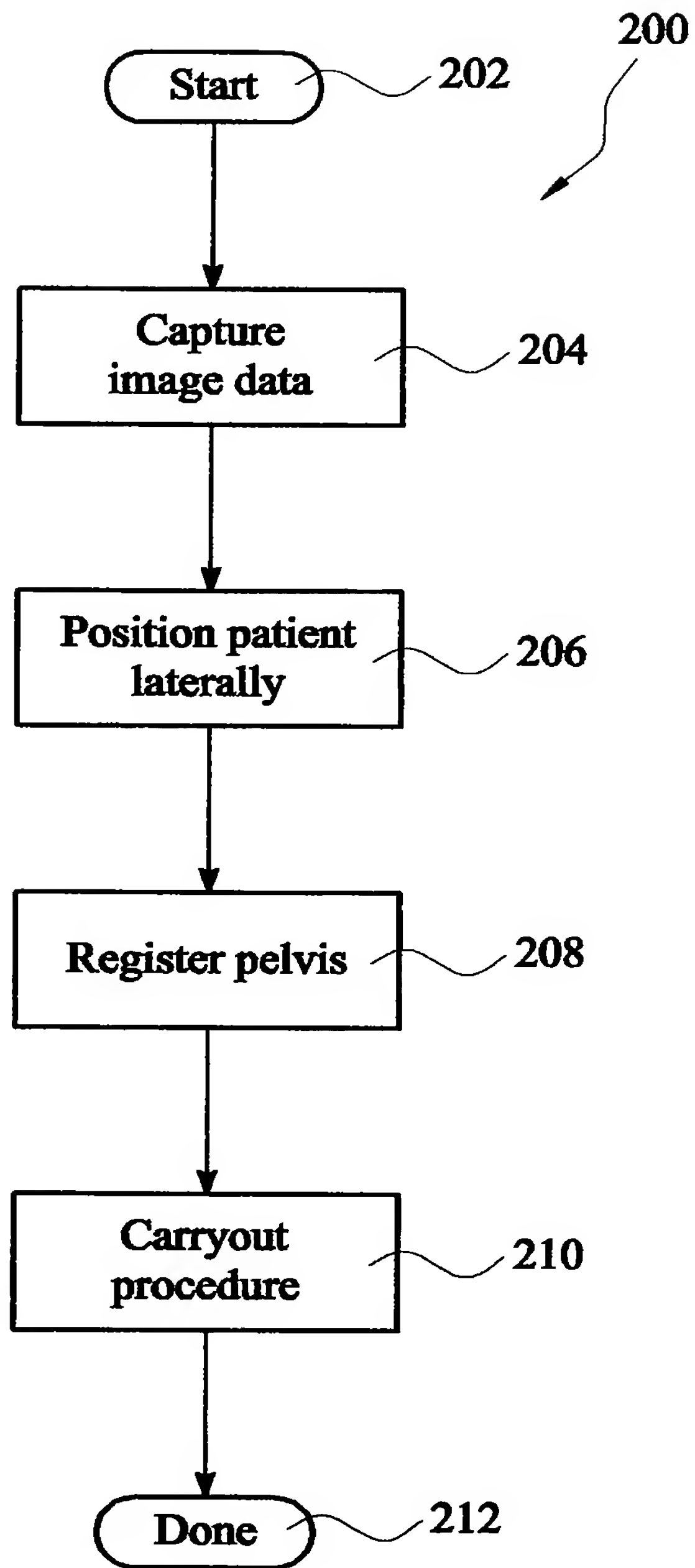

FIG. 2

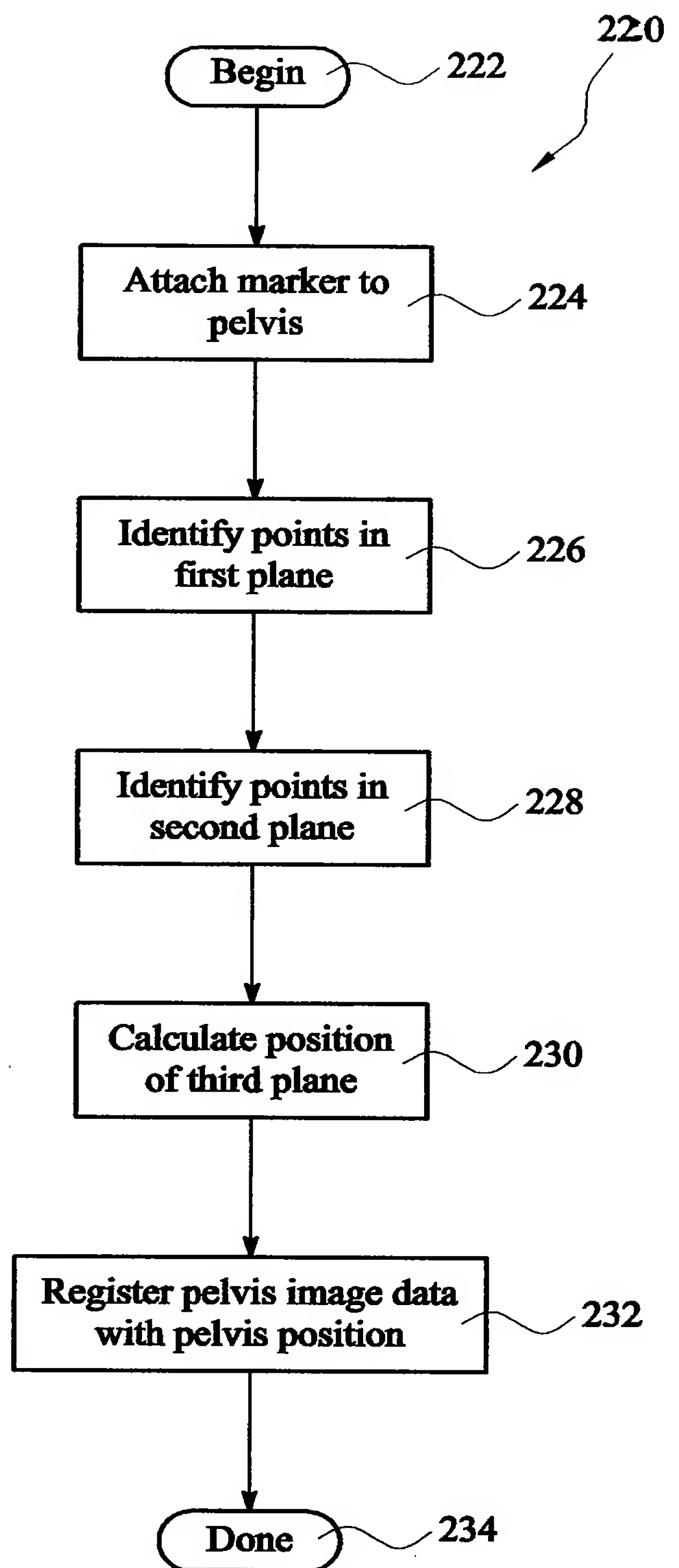

FIG. 3

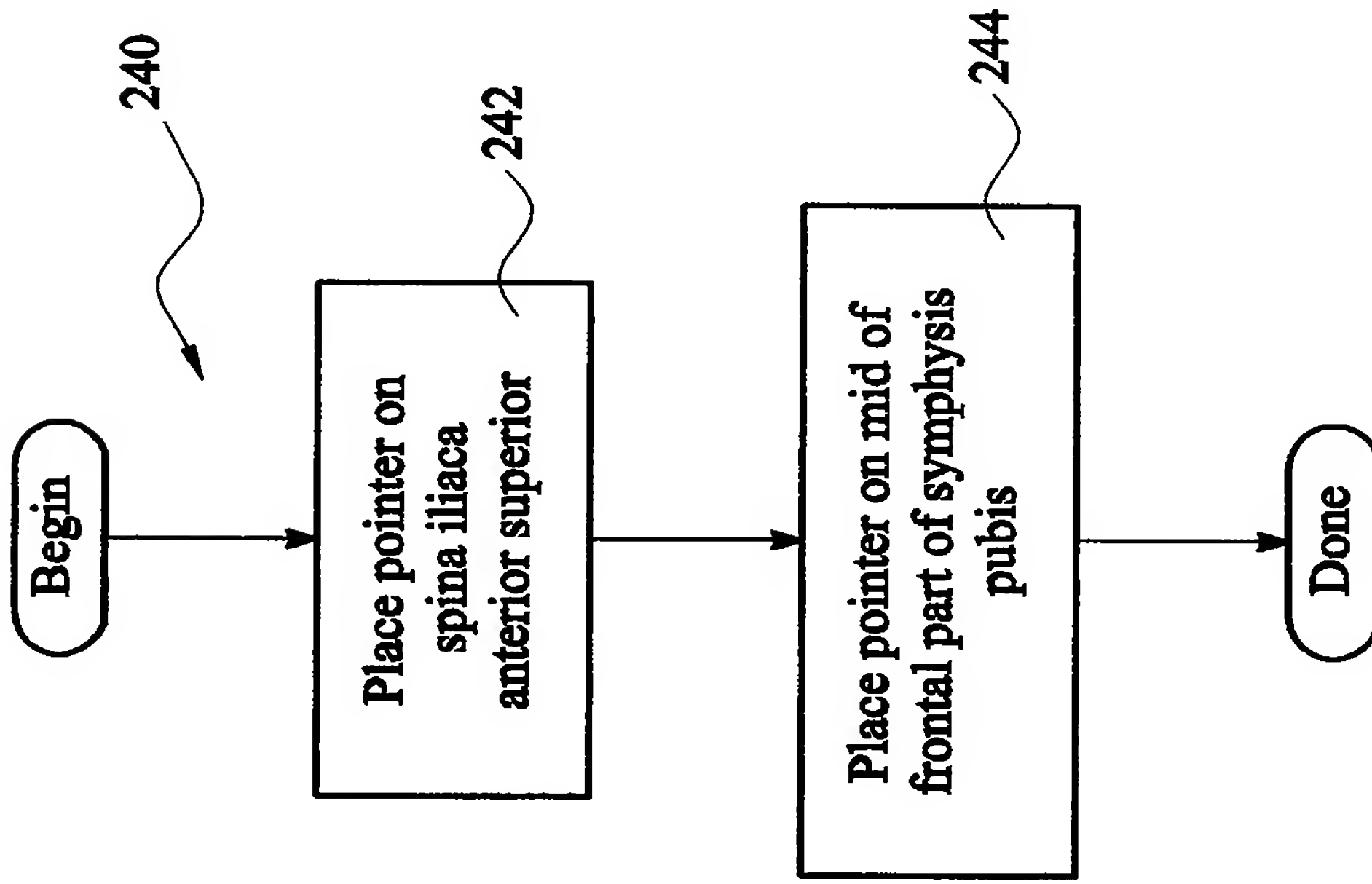

FIG. 4A

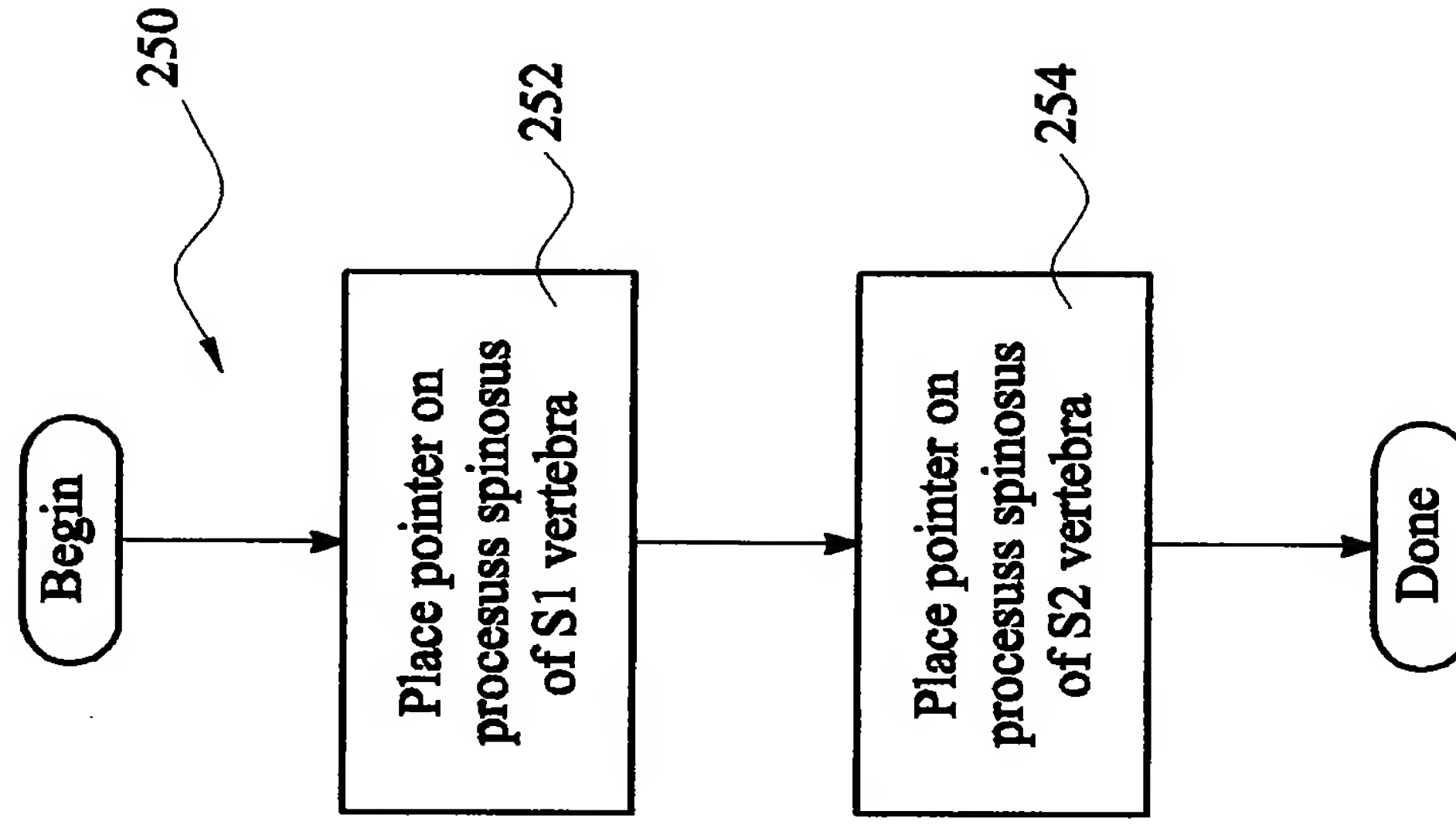

FIG. 4B

-4/6-

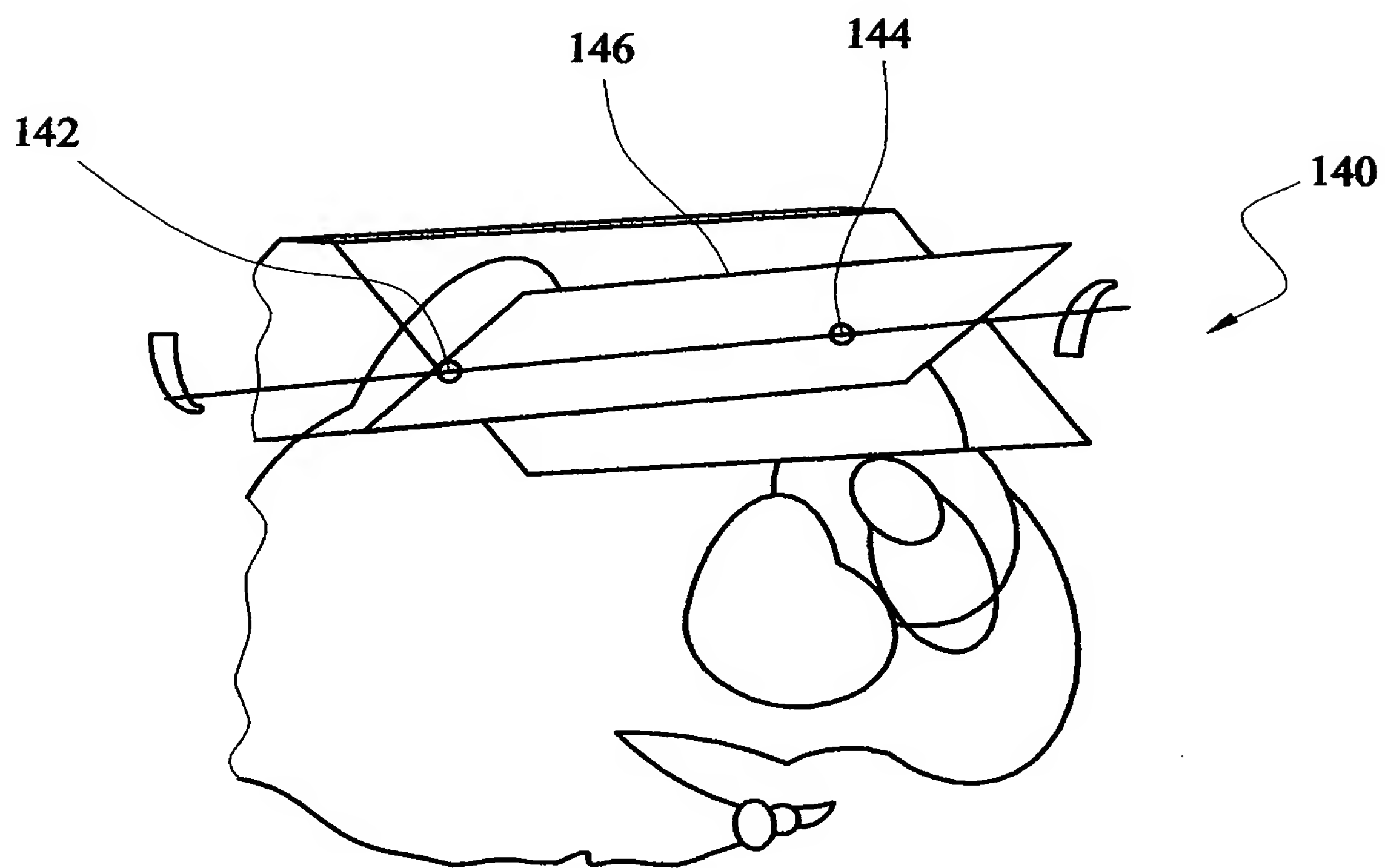

FIG. 5A

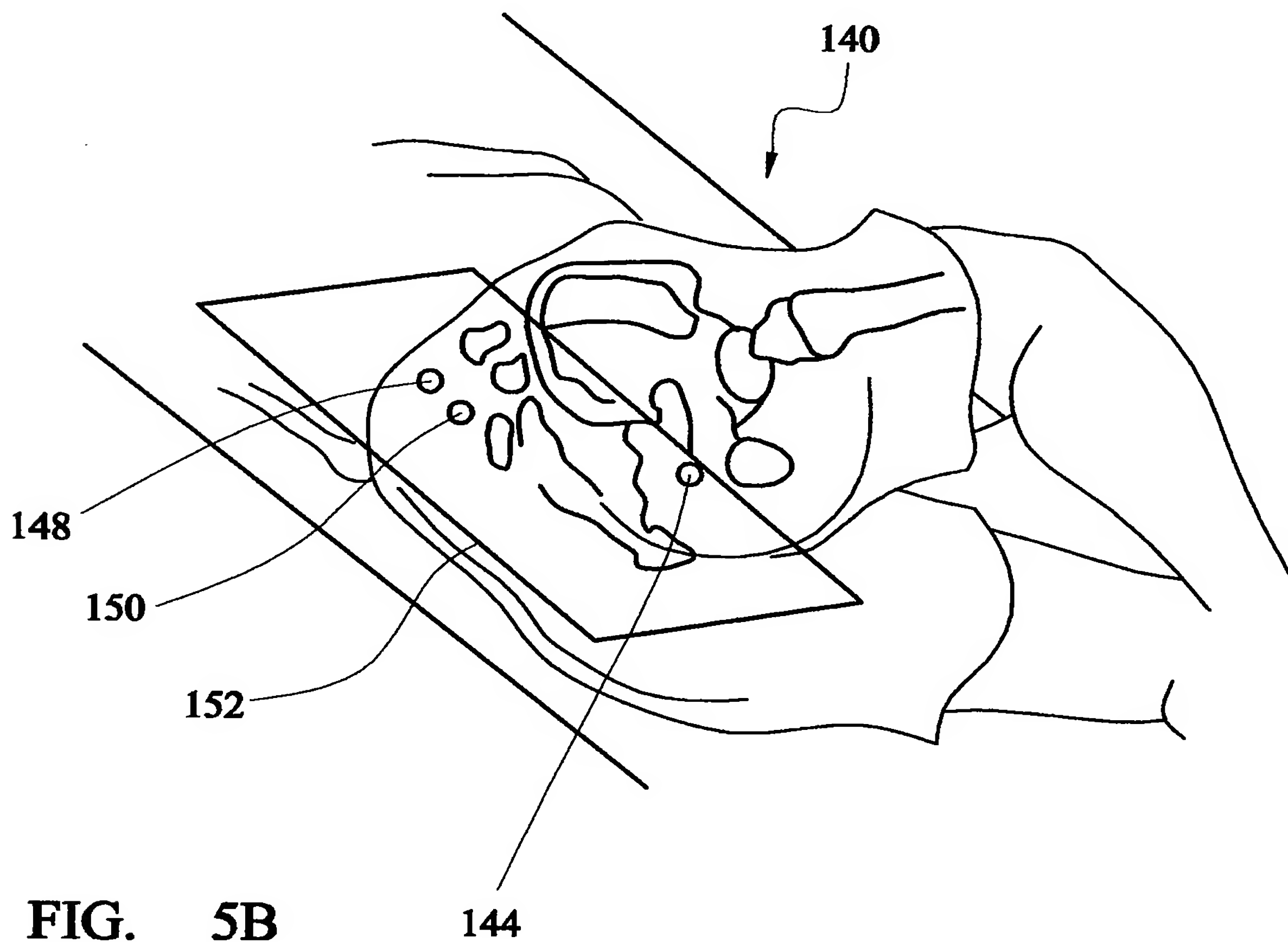

FIG. 5B

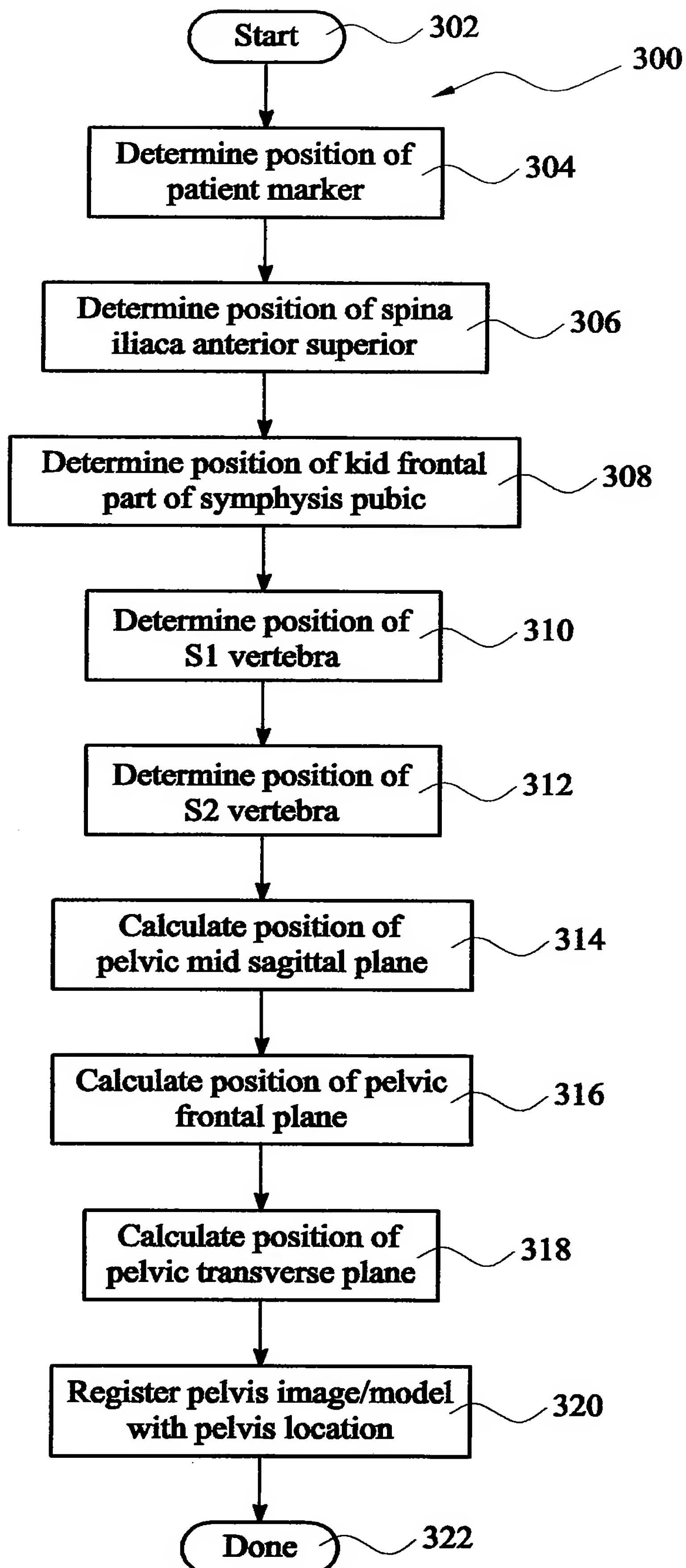

FIG. 6

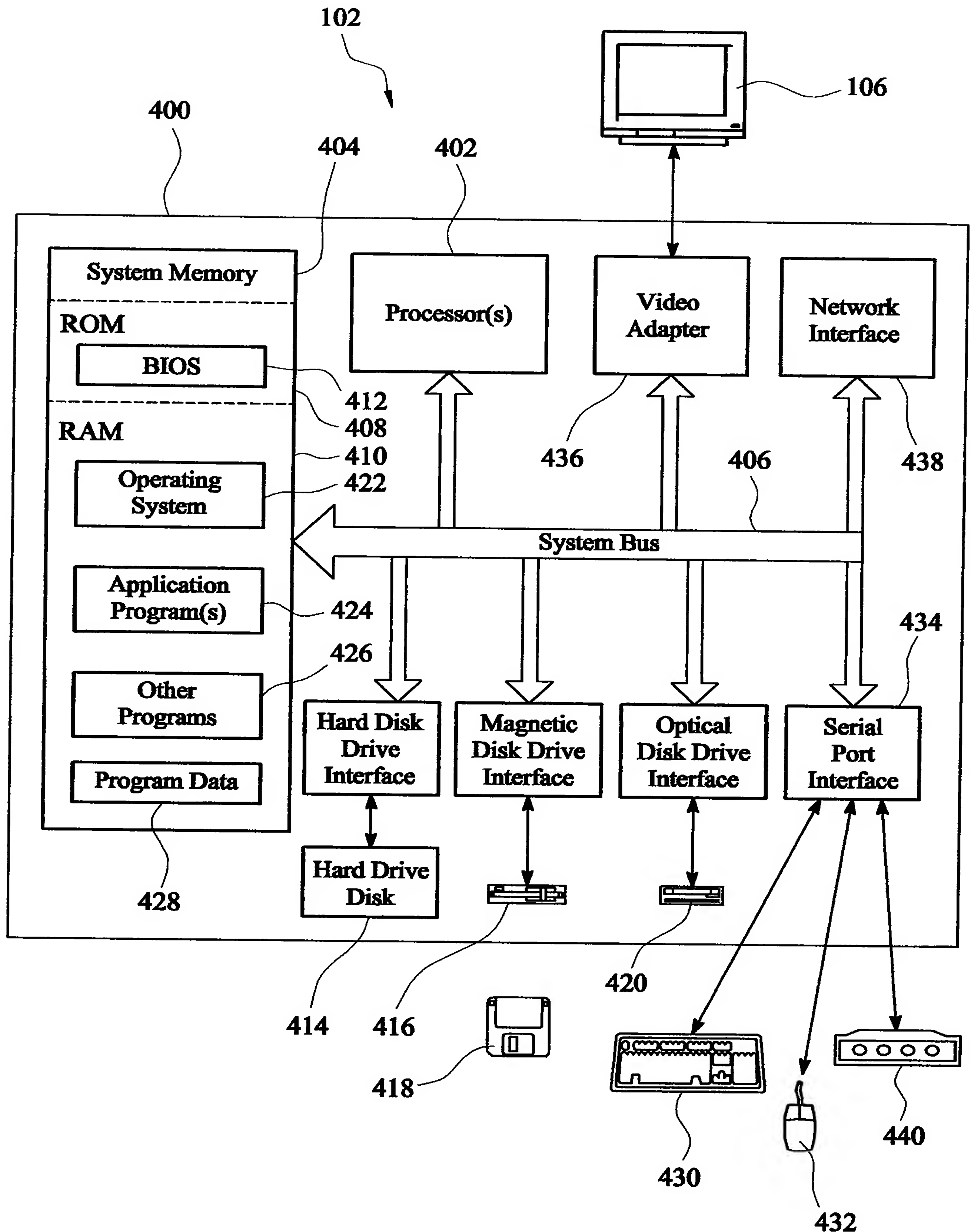

FIG. 7